

Case Report Open Access

Management of Bladder Catheter Knot in a Girl: A Case Report and Review of Literature

Erikci VS^{*1}, Mert M², Özdemir T³ and Köylüoğlu G⁴

¹Associate Professor of Pediatric Surgery, Saglik Bilimleri University, Department Pediatric Surgery, Tepecik Training Hospital, İzmir, Turkey

²Trainee in Pediatric Surgery, Saglik Bilimleri University, Department Pediatric Surgery, Tepecik Training Hospital, İzmir, Turkey

³Associate Professor of Pediatric Surgery, Saglik Bilimleri University, Department Pediatric Surgery, Tepecik Training Hospital, İzmir, Turkey

⁴Professor of Pediatric Surgery, Chief Department of Pediatric Surgery, Saglik Bilimleri University, Department Pediatric Surgery, Tepecik Training Hospital, İzmir, Turkey

*Corresponding author: Erikci VS, Kazım Dirik Mah Mustafa Kemal Cad, Hakkıbey apt No:45 D.10 35100 Bornova-İzmir, Turkey, Fax: +902324330756, Tel: +902324696969, E-mail: verikci@yahoo.com

Citation: Erikci VS, Mert M, Özdemir T, Köylüoğlu G (2018) Management of Bladder Catheter Knot in a Girl: A Case Report and Review of Literature. J Emerg Med Care 1(1): 102

Received Date: June 28, 2018 Accepted Date: September 11, 2018 Published Date: September 13, 2018

Abstract

Urinary catheterisation is a common urologic practice performed in daily medical practice. Despite its safety, the procedure itself is not without complications. As a rare complication of bladder catheterisation, knotting of a urinary catheter is mostly reported in young male children. Knotted catheters are mostly feeding tubes used for diagnostic and therapeutic purposes. Here we present a 3.5-year-old girl with a recurrent urinary tract infection referred to our department following the inability to remove a feeding tube that had been introduced into the bladder to acquire a urine sample. Under general anesthesia, cystoscopic removal of the knotted catheter after deknotting was performed safely. It is aimed in this report to review the presentation, imaging findings and management of a knotted urinary catheter inside the bladder in children and the patient is discussed under the light of relevant literature

Keywords: Urinary Catheter-Catheterisation Complication-Knotting Of Feeding Tube

Introduction

As an ancient medical practice, the use of bladder catheters is a routinely performed procedure in daily practice. In order to minimize traume to the urothelium, these catheters are manufactured with a more pliable form. As a rare but reported complication of urethral catheterisation, inserted catheters for various purposes are known to spontaneously knot inside the human body [1]. As an integral part of daily urological practice, urethral catheters are commonly inserted for diagnostic and therapeutic purposes. It is a safe procedure but it is not free of complications. There are few reports in the literature mentioning the management of spontaneous knotting of urinary catheters in children [2-7]. The incidence with regard to knotting of urethral catheterisation has been estimated to be 2 per one million catheterisations [3]. In this study, we report an instance of a feeding tube knotting within the bladder in a girl. It is also aimed in this report to review the presentation, imaging findings and management of these patients.

Case

A healthy 3.5-year-old girl was brought to the emergency department by her parents because of recurrent urinary tract infection (UTI). The infant was otherwise well and a 5 F infant feeding tube was inserted in the emergency department to acquire a urine sample for further investigation. After getting the urine sample, a resistance was noted on attempted removal of the catheter and it was found to be lodged within the bladder (Figure 1). Inspection of the child revealed that the catheter was deeply inserted into the bladder and become lodged at the catheter level of 21 cm (Figure 2). Under general anesthesia cystoscopy was performed and the feeding tube was found to be knotted (Figure 3). The feeding tube was removed after deknotting within the bladder (Figure 4).

At the end of the procedure control cystoscopy was performed to evaluate the urethra and bladder mucosa which was found to be normal and a foley catheter was inserted into the bladder for urinary drainage. The child made a good post-operative recovery and was discharged home well the following day.

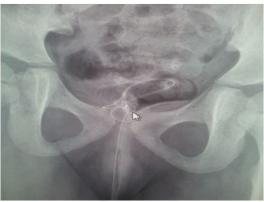

Figure 1: Radiograph showing the knotted catheter in the bladder (Arrow: the knot).

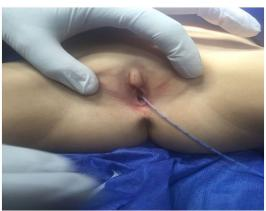

Figure 2: 5F feeding tube lodged at the catheter level of 21 cm.

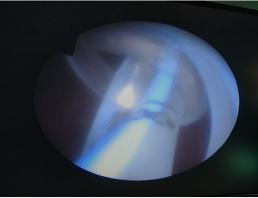

Figure 3: Cystoscopic view showing the knot formation at the distal end of the catheter.



Figure 4: Postoperative view showing the retrieved urethral catheter after deknotting.

Discussion

Urethral catheterisation is a safe procedure that is commonly performed in the pediatric age group in order to obtain urine sample, to relieve urinary retention and for clean intermittent catheterisation in the neurologically impaired patients, to monitor fluid balance in the critically ill children, or in investigation for vesicoureteric reflux which mandates a voiding cystourethrography. Although Foley's catheter is preferred, small feeding tubes (size 5F or 8F) as they are more rigid, freely available and cost effective, are suitable alternatives in infants and children [8-10]. The common complications of urethral catheterisation include infection, urothelial trauma during procedure, perforation, creation of false tracts and dislodgement [11]. Although rarely seen, spontenaous knotting of the catheter inside the urinary tract may be observed in children following urethral catheterisation and this has been described since 1974 [12]. It occurs more frequently in pediatric patients compared to adults and males are more commonly affected compared to females [7, 9, 13, 14]. In a meta-analysis on urethral and ureteral knotting of catheters in children using a Medline search covering the period between 1974 and 2002, a total of 22 children (18 male, 4 female) were retrieved [15]. To the best of our knowledge, our case is the 5th female child with a knotted catheter inside the bladder. Reported complications of removal of knotted catheter inside urinary tract include the need for undergoing general anesthesia, radiation exposure during fluoroscopy, haematuria, urethral trauma, urinary incontinence and stricture formation [16]. It has been reported that the risk factors for knotting of urethral catheters in children include small size of the catheters, the use of feeding tubes as catheters, overestimation of the urethral length and the distance the catheter must be inserted, and previous surgery [3, 9, 14, 17-23]. It is generally believed that excessive coiling of the catheter causes its distal tip to pass an open loop and when withdrawn, the coil tightens into a knot [3,19]. It is important not to insert too much of length of the catheter. The safe insertion lengths of 6 cm in a male newborn and 5 cm in a female newborn and in extremely premature babies with weight of <750 grams the insertion length of <2.5 cm in girls and <5 cm in boys have been recommended [9]. The reason why knotting is more common in children than in adults is attributed to the use of slender and more flexible catheters in pediatric practice [3,19]. Overestimation of the male urethral length is the reason of male preponderance in catheter knotting cases. Bladder spasm has also been proposed as a risk factor and anticholinergic drugs have been suggested to prevent this complication [24]. Another possible explanation for the formation of knot is the water-current produced by the drainage of urine after insertion into a distended bladder. It has been stated that after overinsertion of the tube, the catheter's free end swirls under the influence of the water current and that an open-loop knot is formed [1]. Whatever the the cause of catheter knotting once it happens it should be managed properly. There are several techniques which have been described to retrieve the knotted catheter [3,19]. These include sustained traction under general anesthesia, deknotting the knot using a guidewire, endoscopic removal, percutaneous cystotomy under general anesthesia and open surgery such as cystotomy or urethrotomy [3,17,19, 24-27]. Sustained traction under general anesthesia carries the risk of urethral damage and this technique is not useful when the knot is bulky. Deknotting by the guide-wire manuplation is useful at the early 'open-loop stage' of knot formation when the knot is not tight enough [25]. Although open surgical intervention such as cystotomy or urethrotomy may be alternative choices of management, at the modern era of our century, endoscopic retrieval, if available, should be the first choice of treatment in these children. After removal of the knot, it is recommended that a control cystoscopy be performed to check for injury and bleeding. Hopefully, in our case, after deknotting of the catheter, cystoscopic removal of the catheter with the aid of endoscopic grasper could be possible and the control cystoscopy was found to be normal. In clinical algorithm with regard to management of catheter knotting in urinary tract after urethral catheterisation, our first choice of treatment is endoscopic retrieval. The attention should be directed towards the prevention of this rather rare complication. Unfortunately, many medical staff are unaware of this problem. In a telephone survey reported from Canada comprising 24 emergency departments, it was found that none of the medical staff working in these centers were aware of catheter knotting [28]. Careful selection of the catheters and a better understanding of urethral anatomy and safe insertion lengths are important in prevention of the catheter knotting. Moreover it is important to use urinary catheters instead of feeding tubes because they contain balloon and are stiffer. It has also been reported that silicone catheters are more flexible than others and may predispose to even greater coiling and knot formation and should not be the first choice of use in bladder catheterisation [29]. After insertion of the tube it is also important to secure the tube appropriately otherwise it may fall out of or advance into the bladder giving rise to a possible knot formation [4]. Another measure to prevent knotting is to pass tube gently and as soon as the catheter enters the bladder which is indicated by flow of urine into the tube, the process should be terminated [30]. It is unlikely for the tube to loop and knot sponteanously with a short length of tube inside the bladder.

In conclusion, this rare but hazardous complication should be kept in the minds of medical staff involved in the insertion, maintenance and removal of catheters. Catheters slender than 10F and insertion of excessive length with regard to age and sex of the child should be avoided. If necessarry, balloon-tipped urethral catheters should be used for therapeutic and diagnostic purposes. With proper training and increased the experience of medical staff it will be possible to avoid such a rare but dangerous complication.

References

- 1. Raveenthiran V (2006) Spontaneous knotting of urinary catheters: clinical and experimental observations. Urol Int 77: 317-21.
- 2. Sujijantararar P (2007) Intravesical knotting of a feeding tube used as a urinary catheter. J Med Assoc Thai 90: 1231-3.
- 3. Foster H, Ritchey M, Bloom D (1992) Adventitious knots in urethral catheters: reports of 5 cases. J Urol 148: 1496-8.
- 4. Mayer E, Ankem Mk, Hartnto VH, Barone JG (2002) Management of urethral catheter knot in a neonate. Can J Urol 9: 1649-50.

- 5. Singh RB, Pavithran NM, Parameswaran RM (2005) Knotting of feeding tube used for bladder drainage in hypospadias repair. J Indian Assoc Pediatr Surg 10: 199.
- 6. Lodha A, Ly L, Brindle M, Daneman A, McNamara PJ (2005) Intraurethral knot in a very-low-birth-weight infant: radiological recognition, surgical management and prevention. Pediatr Radiol 35: 713-6.
- 7. Turner W (2004) Intravesical catheter knotting: an uncommon complication of urinary catheterization. Pediatr Emerg Care 20: 115-7.
- 8. Anbu AT, Palmer K (2004) Urethral catheter knotting in preterm neonates. Indian Pediatr 41: 631-2.
- 9. Carlson D, Mowery BD (1997) Standards to prevent complications of urinary catheterization in children: should and should-knots. J Soc Pediatr Nurs 2: 37-41.
- 10. Gnanaraj J, Gnanaraj L (1996) The infant feeding tube: a boon to the rural urologist. Trop Doct 26: 191.
- 11. Sithasanan N, Kihne M, Naidu RR, Ramanujam TM (2006) Twisted fate of bladder catheters. Med J Malaysia 61: 369-70.
- 12. Lissoos I (1974) Knots in the bladder. Br J Urol 46: 346.
- 13. Kanengiser S, Juster F, Kogan S, Ruddy R (1989) Knotting of a bladder catheter. Pediatr Emerg Care 5: 37-9.
- 14. Sugar EC, Firlit CF (1983) Knot in urethral catheter due to improper catheterization technique. Urol 22: 673-4.
- 15. Tsaroucha AK, Polychronidis A, Karayiannakis A, Simopoulos CE (2004) Catheter knots in the urinary tract. Minerva Urol Nefrol 56: 353-7.
- 16. Perera TMR, Gamhewage NC, Aaqiff UMM (2017) A case of intravesical knotting of a feeding tube used as a urethral catheter. Sri Lanka J Child Health 46: 80-1.
- 17. Klein EA, Wood DP, Kay R (1986) Retained straight catheter: complication of clean intermittent catheterization. J Urol 135: 780-1.
- 18. Goetting MG (1988) Bladder catheter knotting: a case report. Henry Ford Hosp Med J 36: 191-2.
- 19. Pearson-Shaver AL, Anderson MH (1990) Urethral catheter knots. Pediatrics 85: 852.
- 20. Parker AC (1993) A rare complication of pediatric catheterization. Pediatr Nurs 19: 194-5.
- 21. Ball R, Horton C JR, Mandell J (1993) Transurethral removal of knotted bladder drainage catheter in a male following bladder neck reconstruction. Urol 41: 234-6.
- 22. Gonzalez CM, Palmer LS (1997) Double-knotted feeding tube in a child's bladder. Urol 49: 772.
- 23. Steinbecker KM, Teague JL (2001) Catheter knotting in a catheterizable urinary reservoir. J Pediatr Surg 36: 516-7.
- 24. Arda IS, Özyaylalı I (2001) An unusual complication of suprapubic catheterization with cystofix: catheter knotting within the bladder. Int J Urol 8: 188-9.
- 25. Harris VJ, Ramilo J (1976) Guide wire manipulation of knot in a catheter used for cystourethrography. J Urol 116: 529.
- 26. Dogra PN, Nabi G, Goel R (2003) Endoscopic removal of knotted urethral catheter: a point of technique. Urol Int 71: 8-9.
- 27. Sarin YK (2011) Spontaneous intravesical knotting of urethral catheter. APSP J Case Rep 2: 1-3.
- 28. Arena B, McGillivary D, Dougherty G (2002) Urethral catheter knotting: be aware and minimize risk. CJEM 4: 1-5.
- 29. Mustafa NA, Lope RJR (2005) Spontaneous knot formation impeding the removal of a silicone urethral catheter. Images Neonatal Med 91.
- 30. Eke N, Fente BG, Echem RC (2013) Spontaneous knotting of a feeding tube in the bladder. Ann Afr Med 12: 40-2.

Submit your next manuscript to Annex Publishers and benefit from:

- **Easy online submission process**
- > Rapid peer review process
- > Online article availability soon after acceptance for Publication
- > Open access: articles available free online
- ➤ More accessibility of the articles to the readers/researchers within the field
- > Better discount on subsequent article submission

Submit your manuscript at http://www.annexpublishers.com/paper-submission.php